

Research

Open Access

Effect of Cr(V) on reproductive organ morphology and sperm parameters: An experimental study in mice

Maria de Lourdes Pereira^{*1}, Ricardo Pires das Neves¹, Helena Oliveira¹, Teresa Margarida Santos² and Júlio Pedrosa de Jesus²

Address: ¹Department of Biology, University of Aveiro, 3810-193, Aveiro, Portugal and ²Department of Chemistry, CICECO, University of Aveiro, 3810-193, Aveiro, Portugal

Email: Maria de Lourdes Pereira^{*} - lpereira@bio.ua.pt; Ricardo Pires das Neves - rdoneves@bio.ua.pt; Helena Oliveira - holiveira@bio.ua.pt; Teresa Margarida Santos - teresa@dq.ua.pt; Júlio Pedrosa de Jesus - jp pedrosa@dq.ua.pt

^{*} Corresponding author

Published: 27 May 2005

Received: 06 January 2005

Environmental Health: A Global Access Science Source 2005, **4**:9 doi:10.1186/1476-069X-4-9

Accepted: 27 May 2005

This article is available from: <http://www.ehjournal.net/content/4/1/9>

© 2005 Pereira et al; licensee BioMed Central Ltd.

This is an Open Access article distributed under the terms of the Creative Commons Attribution License (<http://creativecommons.org/licenses/by/2.0>), which permits unrestricted use, distribution, and reproduction in any medium, provided the original work is properly cited.

Abstract

Background: Cr(V) species are formed during the intracellular reduction of Cr(VI), a ubiquitous environmental pollutant. In this study, the acute toxicity of a physiologically stable Cr(V) compound, $[\text{Cr}^{\text{V}}\text{-BT}]^{2-}$ (BT = bis(hydroxyethyl)aminotris(hydroxymethyl)methane) was investigated in the male reproductive system of sexually mature 60-day-old male ICR-CD1 mice.

Methods: Eight-week-old animals were subcutaneously injected daily with a dose of ca 8 μmol of Cr/mouse, during 5 days. The control group was injected with 0.5 mL of BT buffer. Testis and epididymis morphology was evaluated using light and transmission electron microscopy. Epididymal sperm counts, motility and acrosome integrity were also assayed using standard methods.

Results: Seminiferous epithelium abnormalities were detected in the Cr^V-BT experimental group, including intraepithelial vacuolation, and remarkable degeneration of Sertoli cells, spermatocytes and spermatids. The premature release of germ cells into the tubular lumen was also evident. Histological evaluation of epididymal compartments revealed apparently normal features. However, the epididymal epithelium presented vacuolation. $[\text{Cr}^{\text{V}}\text{-BT}]^{2-}$ induced a reduction in sperm acrosome integrity. However, sperm motility and density were not significantly affected.

Conclusion: This *in vivo* study using a Cr(V) compound, provides evidence for the potential reproductive hazards caused on male reproductive system by species containing chromium in intermediate oxidation states.

Background

Cr(VI) compounds have been declared potent occupational carcinogens by IARC [1]. Although the first report on the development of lung cancer in the chrome ore industry appeared ca 80 years ago [2], several epidemiological studies among workers of almost one hundred dif-

ferent professional categories (chrome plating, stainless-steel welding, pigment and leather tanning) were published since [3-5]. Numerous and different *in vitro* and/or *in vivo* studies have been undertaken either in animals or in humans and today it is known that there is a close relationship between workers health and the amounts of

industrial pollution provoked by industries manufacturing chromium containing materials [1,6,7].

Cytotoxicity and carcinogenicity of Cr(VI) depend on intracellular reduction towards stable and inert Cr(III) compounds [8,9]. During this process Cr(V) and Cr(IV) intermediate states have been gaining major relevance [10-12]. Cr(V) compounds appear as good candidates to elucidate the not yet fully understood mechanism of the intracellular trail of chromium [11,12].

Cr(V) complexes possessing α -hydroxy-carboxylate moieties are believed to act as both structural and biomimetic models for a range of Cr(V) species generated *in vivo* from Cr(VI) in intracellular media [11,12]. The $[\text{Cr}^{\text{V}}\text{-BT}]^{2-}$ complex, has a "design" which exploits an adequate co-ordination capacity to the Cr metal centre together with a strong chelate effect, and is stable under physiologically conditions over a rather long period of time, and therefore seems to be an adequate Cr(V) complex to be explored for *in vivo* studies [13].

Chromium *in vivo* studies in small rodents have dealt essentially with the effects of this element in the usual toxicological target organs. Recent works concern, for example, kidney and liver [10,14], pancreas [15], lungs [6,16-18], brain [19], male reproductive organs [20], skin [21], or even blood [22]. These studies have comprised both particulate chromium compounds, mainly related with lung pathology [16], together with soluble compounds containing chromium in all the available oxidation states, more adequate or available to reach other target organs.

In previous works we have undertaken studies on Cr(VI) and Cr(V) induced alterations on mouse liver [14], and spleen histology [23]. Also, the functional properties of Sertoli cells from mice exposed to Cr(V) were investigated [24]. The purpose of the present study was to assess the effects of $[\text{Cr}^{\text{V}}\text{-BT}]^{2-}$ on the morphology of testis and epididymis of mice.

Methods

Bis(hydroxyethyl)aminotris(hydroxymethyl)methane, (BT) buffer (Fluka) was used and the pH of the solution was adjusted to 7.4 by addition of diluted HCl.

Preparation of the Cr(V) compound $[\text{Cr}^{\text{V}}\text{-BT}]^{2-}$

$[\text{Cr}^{\text{V}}\text{-BT}]^{2-}$ was prepared *in situ* from a Cr(V) precursor, Na $[\text{Cr}^{\text{V}}\text{O}(\text{ehba})_2]$ (ehba = sodium bis(2-ethyl-2-hydroxybutanoate)oxochromato(V)), following a method described elsewhere [13].

Animals and Treatment

The *in vivo* studies were carried out on 10 (*per group*) sexually mature 60-day-old male ICR-CD1 mice (Harlan

Interfauna Iberica SA, Barcelona, Spain). Mice were housed at a constant temperature ($22 \pm 2^\circ\text{C}$), relative humidity (40–60%) *vivarium* on a light-dark 12 h/12 h cycle; water and food were provided *ad libitum*; animals were allowed to acclimatise for one week before experimental use. After this period one group of mice was subcutaneously injected daily with a dose of 8 μmol of Cr/mouse over 5 days [15]. A control group of animals was similarly injected with the vehicle (0.5 mL BT). On day six, all animals were sacrificed, under ether anaesthesia, for testis and epididymis removal.

All assays with animals were conducted in accordance with the institutional guidelines for ethics in animal experiments (Rule n° 86/609/CEE – 24/11/92).

Ultrastructural studies

Body and organ weights were recorded. Some fragments of testis and cauda epididymis were fixed by immersion in 2.5% glutaraldehyde for 2 hours, postfixed with osmium tetroxide, and routinely prepared for transmission electron microscopy studies. Semithin sections, made with a Supernova Reichert ultramicrotome, were stained with toluidine blue for light microscopy observation. Ultrathin sections (golden colour of interference) were also prepared using a diamond knife. Then, these sections were stained with uranyl acetate and lead citrate, and observed under a Hitachi electron microscope at 100 kV.

Sperm motility

Both epididymides were removed to a Petri dish containing Modified Tyrode's medium prepared according to Fraser [25]. The cauda epididymis was disrupted through an incision with a scissors previously wrapped with Parafilm®, and was kept for 30 min at 35°C to promote the release of sperm into the medium. Then, sperm were collected with a micropipette (aliquot 20 μL) to a slide for motility analysis. Sperm motility was determined by counting all progressive sperm, the non-progressive and the immotile sperm in the same field. In each preparation at least 100 sperm was counted. This motility assessment was repeated in a new preparation from the same semen sample.

Sperm concentration

A small amount of sperm suspension was collected with a tube and was centrifuged for 5 min to 1000 g. The pellet was suspended in new media. A small amount (20 μL) of suspension was diluted 1:1 with distilled water. The sperm concentration was determined by counting the number of cells on a haemocytometer (Neubauer Improved Chamber).

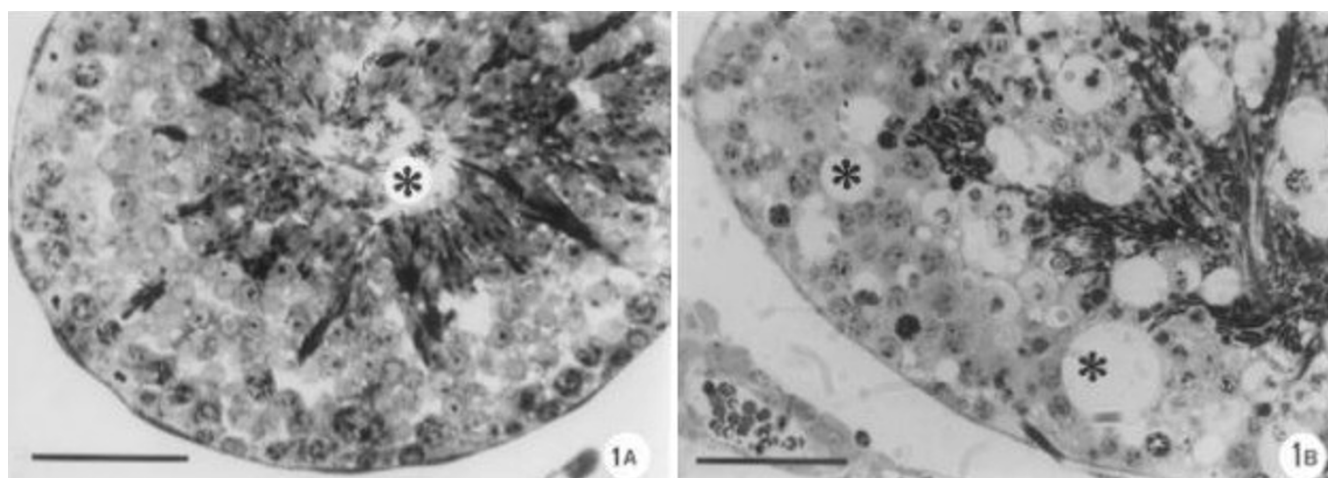

Figure 1
(A-B) – Light micrographs of the testis. Toluidine blue staining; (A) Control. Normal germinal epithelium evidencing a lumen (*); bar = 40 µm. (B) Cr(V)-treated group. Remarkable degeneration and disorganization of the seminiferous tubules is noted. Some intraepithelial vacuoles are evidenced (*). The sloughing of necrotic cells are also seen; bar = 40 µm.

Acrosome integrity

Acrosome integrity was determined according to Lu and Shur [26]. The sperm were fixed in 5% formaldehyde in PBS for 30 min at 23 °C. Fixed sperm were collected by centrifugation at 1000 g for 5 min and were then resuspended in 500 µL 0.1 M ammonium acetate pH 9.0. Sperm were washed once on the buffer and then resuspended in 100 µL ammonium acetate. An aliquot (20 µL) of this suspension was dried on a glass slide and was stained for 2 min at 23 °C with 0.22 Coomassie blue G250 in 50% methanol/10% glacial acetic acid. After staining, the slides were rinsed with tap water, air-dried and mounted. The acrosome integrity was assayed by an intense staining on the anterior region of sperm head under 400× magnification.

Results

In the current study, all animals survived until the end of the dosage period. Additionally, no abnormal behaviour was observed, and at sacrifice, none of the animals evidenced any macroscopic lesions. Their body weight at the start and at the end of the experiment was 32 ± 3 g, and no loss or gain in body weight was noticed along the experiments. Also, no differences were noted between the organ weights of controls and Cr(V)-injected animals over the period of these experiments (testis weight = 267 ± 2 mg; epididymis = 96 ± 1 mg). The seminiferous tubules in control mice demonstrated regular features (Figure 1A). However, degenerative histological changes were observed in the epithelium of seminiferous tubules of treated animals (Figure 1B). These changes were uniform within the testis,

ranging from Sertoli cells to highly mature germ cells. Intraepithelial vacuoles were clearly observed. Abnormalities affecting nearly all stages of germ cell development were seen in the seminiferous tubules, being evident necrotic mass of germ cells. In addition, all the animals injected with $[\text{Cr}^{\text{V}}\text{-BT}]^{2-}$ were affected equally.

The ultrastructural features of the basal as well as the upper compartments of the seminiferous tubules in control animals revealed regular morphology. However, $[\text{Cr}^{\text{V}}\text{-BT}]^{2-}$ injected mice evidenced degenerative changes within the Sertoli cells and irregular features of spermatids, and displacement towards the lumen (Figures 2A–C). Necrotic and vacuolated germ cells were also present.

Epithelial cells of cauda epididymis from $[\text{Cr}^{\text{V}}\text{-BT}]^{2-}$ treated animals also exhibited a large number of vacuoles (Figure 3). However, other portions like the boundary tissue, revealed apparently normal features.

Table 1 shows that $[\text{Cr}^{\text{V}}\text{-BT}]^{2-}$ induced a slight reduction in sperm motility and density, although the differences when compared to controls were not statistically significant. Sperm acrosome integrity of mice treated with $[\text{Cr}^{\text{V}}\text{-BT}]^{2-}$ was significantly lower than sperm acrosome integrity of the controls.

Discussion

Cr(VI) is known to be toxic to animals and humans [3]. However implementation of both environmental and occupational regulations have been established to

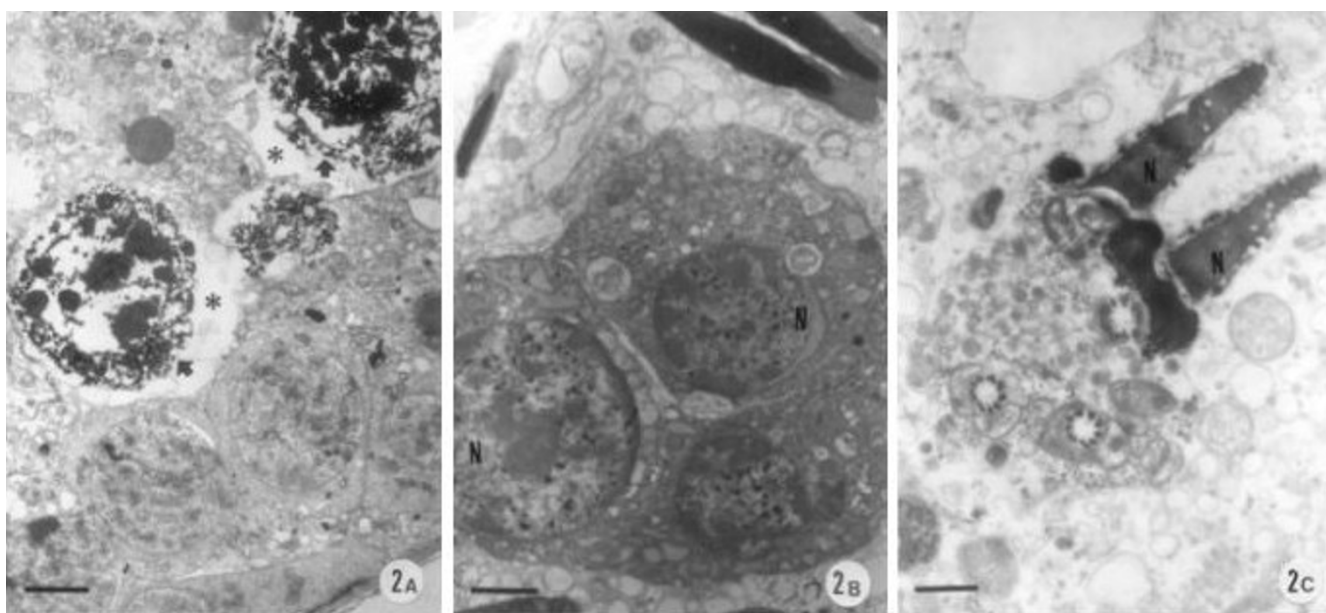

**Figure 2**

(A-C) -Electron micrographs of the seminiferous epithelium in Cr(V)-treated group. Uranyl acetate and lead citrate staining; (A) Ultrastructural morphology of the basal portion of a seminiferous tubule exhibiting widening of intercellular spaces (*) and necrotic germ cells (arrows); Bar = 3 μm ; (B) Portion of a degenerative symplast where several nuclei (N) are seen; Bar = 2 μm ; (C) Abnormal aspect of a late giant spermatid evidencing the head and the neck pieces; N – nucleus; Bar = 1 μm .

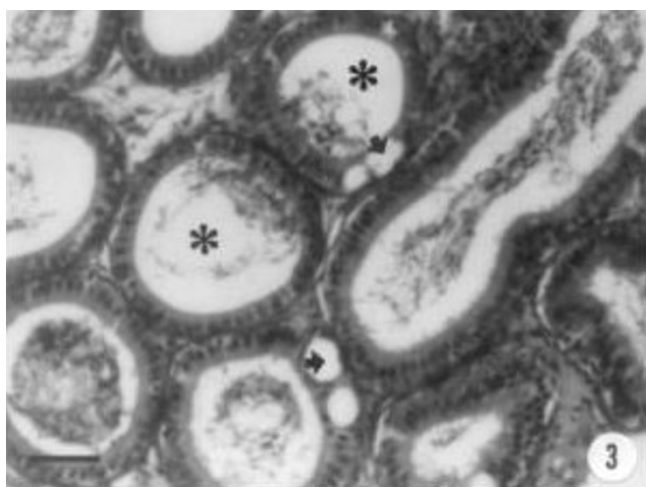

**Figure 3**

Light micrograph of the epididymis in Cr(V)-treated group. Some epithelial vacuoles are evidenced (arrow). Reduction of cells within the lumen is also shown (*); toluidine blue staining; Bar = 60 μm .

decrease of the hazards caused by the different types of compounds of this element. Nevertheless their associated toxicity mechanism(s) still remain unclear. For this reason, a better knowledge of the action of chromium species in intermediate oxidation states, for example, that Cr(V), is relevant in the understanding the harmful effects of chromium.

Mainly due to the poor knowledge of the role of chromium in the intermediate oxidation state Cr(V), which is considered the first step in the potentially long and harmful Cr(VI) intracellular reduction [1,3,11,12], *in vivo* experimental studies with $[\text{Cr}^{\text{V}}\text{-BT}]^{2-}$ have been undertaken in the present work.

The results of this study indicate that Cr(V), in the form of $[\text{Cr}^{\text{V}}\text{-BT}]^{2-}$, is a male reproductive toxicant, causing several histological and ultrastructural changes in mice spermatogenesis, including alterations in both Sertoli and germ cells. The presence of strongly stained exfoliated germ cells in the lumen of seminiferous tubules of $[\text{Cr}^{\text{V}}\text{-BT}]^{2-}$ treated animals demonstrates a degenerative process in this epithelium. As shown by the results of the present work, the exfoliation process is remarkable when com-

Table 1: Effect of [Cr^V-BT]²⁻ on sperm motility (%), density, and acrosome integrity (% of total)

		Control	[Cr ^V -BT] ²⁻
Motility (%)	Progressive	34.0 ± 2.2	27.1 ± 7.2
	Non-progressive	20.3 ± 4.1	22.9 ± 7.8
	Immotile	45.8 ± 3.1	48.1 ± 7.4
Density (×10 ⁶)		10.1 ± 2.02	9.07 ± 2.96
Intact acrosomes (%)		82.4 ± 1.98	73.6 ± 2.2*

Note: Data are mean and standard deviation. *Values are significantly reduced ($P < 0.05$) compared to the controls, using t-test.

pared with testis injuries reported for other toxicants [20,27].

Cauda epididymis also presented some epithelial vacuolation. Similar results have been described for the epididymal epithelial cells of rats treated, for example, with lead acetate [28].

These results suggest that [Cr^V-BT]²⁻ beyond inducing alterations in testis and epididymis histology and ultrastructure also induces a reduction in sperm motility and density. Other authors have also described a reduction in epididymal sperm counts and sperm motility in rats treated with other chromium compounds, namely CrO₃ [20]. Here, the reduction of acrosome sperm integrity in mice exposed to Cr(V) is a sign of sperm lost of fertilizing potential, reflecting its inability to penetrate the zona pellucida [29]. Our previous studies have shown that Cr(V) affected the functional properties of Sertoli cells [24]. These results show evidence that other components of testis are important toxicological targets of Cr(V) compounds.

Keeping in mind that the mammalian testis and epididymis provide a suitable and necessary environment for spermatogenesis, maturation, and storage of spermatozoa, the damaged induced by [Cr^V-BT]²⁻ compound appears of great importance in the understanding of the biological effects of chromium in regard to male reproductive function.

Further studies are now underway in our laboratories concerning other organs and other type of experiments, which combine different factors such as several doses, time intervals, and different chromium compounds. The aim is to obtain dose-response data and eventually to identify toxicity limits of toxicology for these types of compounds and finally to clarify the mechanisms of chromium induced toxicity.

List of abbreviations

BT

bis(hydroxyethyl)aminotris(hydroxymethyl)methane

ehba – sodium bis(2-ethyl-2-hydroxybutanoate)oxochromato(V)

CrO₃ – Chromic acid

Competing interests

The author(s) declare that they have no competing interests.

Authors' contributions

MLP, TMS, and JP conceived the study, and participated in its design and coordination and helped to draft the manuscript. TMS participated in the preparation of the Cr(V) compound [Cr^V-BT]²⁻, and completed the review of literature. RPN, and HO carried out the experimental study with mice, namely the histological, and motility, acrosome integrity, and count of sperm cells under Cr(V) exposure, and performed the statistical analysis. MLP carried out the ultrastructural studies. All authors read, discussed, and approved the final manuscript.

Acknowledgements

Authors wish to thank the Research Centre on Ceramic and Composite Materials (CICECO) and Research Project CTS/22 from Aveiro University.

References

1. IARC: **Monographs on the Evaluation of Carcinogenic Risks to Humans: Chromium, Nickel and Welding.** International Agency for Research on Cancer (Lyon) 1990:49.
2. Bloomfield J, Blum W: **Health hazards in chromium plating.** *Public Health Reports* 1928, **43**:2330-2351.
3. Dayan AD, Paine AJ: **Mechanisms of chromium toxicity, carcinogenicity and allergenicity: review of the literature from 1985 to 2000.** *Human Exp Toxicol* 2001, **20**:439-451.
4. Gibb HJ, Lees PS, Pinsky PF, Rooney BC: **Lung cancer among workers in chromium chemical production.** *Am J Ind Med* 2000, **38**:115-126.
5. Benova D, Hadjidekova V, Hristova R, Nikolova T, Boulanova M, Georgieva I, Grigorova M, Popov T, Panev T, Georgieva R, Natarajan A, Darroudi F, Nilsson R: **Cytogenetic effects of hexavalent chromium in Bulgarian chromium platers.** *Mutat Res* 2002, **514**:29-38.

6. Antonini JM, Lewis AB, Roberts JR, Whaley DA: **Pulmonary effects of welding fumes: review of worker and experimental animal studies.** *Am J Ind Med* 2003, **43**:350-360.
7. Medeiros MG, Rodrigues AS, Batoreu MC, Laires A, Rueff J, Zhitkovich A: **Elevated levels of DNA-protein crosslinks and micronuclei in peripheral lymphocytes of tannery workers exposed to trivalent chromium.** *Mutagenesis* 2003, **18**:19-24.
8. Quievryn G, Peterson E, Messer J, Zhitkovich A: **Genotoxicity and mutagenicity of Cr(VI)/ascorbate-generated DNA adducts in human and bacterial cells.** *Biochemistry* 2003, **42**:1062-1070.
9. Bagchi D, Stohs SJ, Downs BW, Bagchi M, Preuss HG: **Cytotoxicity and oxidative mechanisms of different forms of chromium.** *Toxicology* 2002, **180**:5-22.
10. Yuann JM, Liu KJ, Hamilton JW, Wetterhahn KE: **In vivo effects of ascorbates and glutathione on the uptake of chromium, formation of Cr(V), Cr-DNA binding and 8-hydroxy-2'-deoxyguanosine in liver and kidney of osteogenic disorder Shionogi rats following treatment with Cr(VI).** *Carcinogenesis* 1999, **20**:1267-1275.
11. Codd R, Dillon C, Levina A, Lay P: **Studies on the genotoxicity of chromium: from the test tube to the cell.** *Coord Chem Rev* 2001, **216-217**:537-582.
12. Levina A, Codd R, Dillon C, Lay P: **Chromium in Biology: toxicology and nutritional aspects.** *Prog Inorg Chem* 2003, **51**:145-250.
13. Fonkeng BS, Moghaddas S, Bose RN: **Electron paramagnetic resonance, kinetics of formation and decomposition studies of (bis(hydroxyethyl)amino-tris(hydroxymethyl) methane)oxochromate(V): a model Cr(V) complex for DNA damage studies.** *J Inorg Biochem* 1998, **72**:163-171.
14. das Neves RP, Santos TM, Pereira Mde L, de Jesus JP: **Comparative histological studies on liver of mice exposed to Cr(VI) and Cr(V) compounds.** *Hum Exp Toxicol* 2002, **21**:365-369.
15. Solis-Heredia MJ, Quintanilla-Vega B, Sierra-Santoyo A, Hernandez JM, Brambila E, Cebrian ME, Albores A: **Chromium increases pancreatic metallothionein in the rat.** *Toxicology* 2000, **142**:111-117.
16. Yu JJ, Kim KJ, Chang HK, Song KS, Han KT, Han JH, Maeng SH, Chung YH, Park SH, Chung KH, Han JS, Chung HK: **Patterns of deposition of stainless steel welding fume particles inhaled into the respiratory systems of Sprague-Dawley rats exposed to a novel welding fume generating system.** *Toxicol Lett* 2000, **116**:103-111.
17. D'Agostini F, Izzotti A, Bennicelli C, Camoirano A, Tampa E, De Flora S: **Induction of apoptosis in the lung but not in the liver of rats receiving intra-tracheal instillations of Cr(VI).** *Carcinogenesis* 2002, **23**:587-593.
18. Antonini JM, Taylor MD, Zimmer AT, Roberts JR: **Pulmonary responses to welding fumes: role of metal constituents.** *J Toxicol Environ Health A* 2004, **67**:233-249.
19. Travacio M, Polo JM, Llesuy S: **Cr(VI) induces oxidative stress in the mouse brain.** *Toxicology* 2001, **162**:139-148.
20. Li H, Chen Q, Li S, Yao W, Li L, Shi X, Wang L, Castranova V, Vallayathan E, Chen C: **Effect of Cr(VI) exposure on sperm quality: human and animal studies.** *Ann Occup Hyg* 2001, **45**:505-511.
21. Liu K, Mäder K, Shi X, Swartz H: **Reduction of carcinogenic Cr(VI) on the skin of living rats.** *Magn Reson Med* 1997, **38**:524-526.
22. Sakurai H, Takechi K, Tsuboi H, Yasui H: **ESR characterisation and metalokinetic analysis of Cr(V) in the blood of rats given carcinogen Cr(VI) compounds.** *J Inorg Biochem* 1999, **76**:71-80.
23. das Neves RP, Santos TM, de Pereira ML, de Jesus JP: **Cr(VI) induced alterations in mouse spleen cells. A short term assay.** *Cytobios* 2001, **106**:27-34.
24. Pereira ML, Santos TM, das Neves RP, Costa FG, de Jesus JP: **Cr(V) involvement in the toxicity pathway of testicular damage.** *Asian J Androl* 2002, **4**:153-155.
25. Fraser LR: **Mouse sperm capacitation in vitro involves loss of a surface-associated inhibitory component.** *J Reprod Fert* 1984, **72**:373-384.
26. Lu Q, Shur BD: **Sperm from β 1,4-galactosyltransferase-null mice are refractory to ZP3-induced acrosome reactions and penetrate the zona pellucida poorly.** *Development* 1997, **124**:4121-4131.
27. Singh SK, Chakravarty S: **Effect of nitrofurazone on the reproductive organs in adult male mice.** *Asian J Androl* 2001, **3**:39-44.
28. Wiszniewska B, Marchlewicz M, Piasecka M, Wenda-Rozewicka L, Swider-Al-Amawi M: **Phospholipid content and lamellar structures in the epididymal epithelial cells of rats treated chronically with lead acetate [Pb(II)].** *Folia Biol* 1998, **46**:215-224.
29. Zeginiadou T, Papadimas J, Mantalenakis S: **Acrosome reaction: methods for detection and clinical significance.** *Andrologia* 2000, **32**:335-343.

Publish with **BioMed Central** and every scientist can read your work free of charge

"BioMed Central will be the most significant development for disseminating the results of biomedical research in our lifetime."

Sir Paul Nurse, Cancer Research UK

Your research papers will be:

- available free of charge to the entire biomedical community
- peer reviewed and published immediately upon acceptance
- cited in PubMed and archived on PubMed Central
- yours — you keep the copyright

Submit your manuscript here:
http://www.biomedcentral.com/info/publishing_adv.asp

